Society For Biomaterials

Effects of a cell-free method using collagen vitrigel incorporating TGF- β 1 on articular cartilage repair in a rabbit osteochondral defect model

Hideyuki Maruki,¹ Masato Sato,² Toshiaki Takezawa,³ Yoshiki Tani,² Munetaka Yokoyama,² Takumi Takahashi,² Eriko Toyoda,² Eri Okada,² Shigehisa Aoki,⁴ Joji Mochida,² Yoshiharu Kato¹

¹Department of Orthopaedic Surgery, Tokyo Women's Medical University, 8-1 Kawada-cho, Shinjuku-ku, Tokyo 162-8666, Japan

²Department of Orthopaedic Surgery, Surgical Science, Tokai University School of Medicine, 143 Shimokasuya, Isehara, Kanagawa 259-1193, Japan

³Transgenic Animal Research Center, National Institute of Agrobiological Sciences, 2 Ikenodai, Tsukuba, Ibaraki 305-0901, Japan

⁴Department of Pathology and Microbiology Faculty of Medicine, Saga University, 5-1-1 Nabeshima, Saga 849-8501, Japan

Received 26 April 2016; revised 31 August 2016; accepted 12 September 2016 Published online 12 October 2016 in Wiley Online Library (wileyonlinelibrary.com). DOI: 10.1002/jbm.b.33792

Abstract: We studied the ability of collagen vitrigel material to repair cartilage *in vivo* when used alone or with transforming growth factor- β (TGF- β). We measured the time course and quantity of TGF- β 1 released from the collagen vitrigel *in vitro* to quantify the controlled release of TGF- β 1. Over 14 days, 0.91 ng of TGF- β was released from the collagen vitrigel. Osteochondral defects were made in the femoral trochlear groove in 36 Japanese white rabbits, which were divided into three groups: untreated group (group A), collagen vitrigel-implanted group (group B), and TGF- β 1-incorporated collagen vitrigel-implanted group (group C). The weight distribution ratio between the affected and unaffected limbs served as an indicator of pain. Animals were sacrificed at 4 and 12 weeks after surgery, and their tissues were assessed histologically. The weight distribution ratio increased in all groups and did not differ significantly between groups at 12 weeks. Group A needed 6 weeks to attain maximum improvement, and groups B and C showed nearmaximum improvement at 4 and 2 weeks, respectively. The International Cartilage Repair Society II score improved significantly in group C relative to the other groups. These findings suggest that sustained, slow release of TGF- β caused early pain mitigation and cartilage repair. © 2016 Wiley Periodicals, Inc. J Biomed Mater Res Part B: Appl Biomater, 105B: 2592–2602, 2017.

Key Words: TGF- β , collagen vitrigel, controlled release, cartilage repair, articular cartilage

How to cite this article: Maruki H, Sato M, Takezawa T, Tani Y, Yokoyama M, Takahashi T, Toyoda E, Okada E, Aoki S, Mochida J, Kato Y. 2017. Effects of a cell-free method using collagen vitrigel incorporating TGF-β1 on articular cartilage repair in a rabbit osteochondral defect model. J Biomed Mater Res Part B 2017:105B:2592–2602.

INTRODUCTION

Since the report by Brittberg et al.¹ describing the implantation of cultured autologous chondrocytes, various cartilage regeneration treatments have been studied.^{2–4} Treatments such as bone drilling and mosaicplasty are mainstays in the field of orthopedics. However, these methods have some problems, including narrowness of the treatment range, replacement of repair tissue with fibrous cartilage and not hyaline cartilage, and the need to harvest a graft.^{5–7} We have developed a technique that uses cell sheets produced in temperature-responsive culture dishes developed by Okano et al.^{8,9} to improve the repair of articular cartilage tissue and to treat a broad range of articular cartilage defects such as osteoarthritis of the knee. Chondrocyte sheets can help to repair articular cartilage defects by stimulating growth of hyaline-like cartilage.^{10–17} A study of the mechanism of action of these cell sheets has confirmed that transforming growth factor- β (TGF- β), prostaglandin E₂, and other humoral factors also play important roles in the repair of articular cartilage tissue and that TGF- β plays a particularly important role.¹⁷ TGF- β inhibits interleukin-1 (IL-1) and other catabolic cytokines, reportedly acts to promote cell proliferation and extracellular matrix production by articular chondrocytes, and promotes differentiation of mesenchymal stem cells into chondrocytes.^{17,18}

There are five TGF- β isoforms, which have 70–80% homology in their amino acid sequences. Three isoforms

Correspondence to: Masato Sato; e-mail: sato-m@is.icc.u-tokai.ac.jp

Contract grant sponsor: Supported by a Health Labour Sciences Research Grant from the Ministry of Health, Labour, and Welfare of Japan; contract grant number: No. 12103253

Contract grant sponsor: Agri-Health Translational Research Project Grants from the Ministry of Agriculture, Forestry and Fisheries of Japan; contract grant numbers: No. 6240 to M. Sato and No. 6110 to T. Takezawa



FIGURE 1. Collagen vitrigel. Photographs were obtained after the collagen vitrigel was rehydrated in PBS at room temperature 30°C for 30 min. (a) The collagen vitrigel used for this study was formed into a thin, round sheet 15 mm in diameter. The quantity of collagen in the vitrigel was 5.0 mg/cm². The collagen vitrigel was irradiated by an electron beam, stored in the dark at 25°C, and rehydrated in PBS just before use. (b) Scanning electron microscopy images of the collagen vitrigel membrane were obtained using a JSM 6510 instrument (JEOL, Tokyo, Japan) at an accelerating voltage of 20 kV. Original magnification is ×10,000. Bars = 1 μ m. (c) and (d) Transmission electron microscopy images of the collagen vitrigel membrane obtained using a JEM-1210 instrument (JEOL). (c) Bars = 1 μ m and (d) bars = 500 nm.

(TGF- β 1, TGF- β 2, and TGF- β 3) exist in humans.¹⁹ TGF- β 1 is particularly useful for regenerating cartilage tissue.²⁰⁻²² TGF- β is most effective when a certain concentration is maintained in the lesion, although the brevity of its duration of activity has been reported as a disadvantage.^{19,23,24} Although the short-term action of injected TGF- β alone has been studied extensively in animal models, such injection leads to the deposition of cartilage fibrocartilage, and a better method is needed to stimulate defect repair by hyaline cartilage.²⁰

Conventional collagen gel comprises low-density collagen fibrils, which make it soft and difficult to handle. Takushi et al.²⁵ reported that drying a thermally denatured protein gel to remove gradually both free and bound water allows the gel to be converted into a hard transparent material similar to glass. Takezawa et al.²⁶ applied this vitrification process to conventional collagen gel and extended this work by rehydrating the vitrified collagen gel to produce a high-density gel comprising collagen fibrils—a novel biomaterial named "collagen vitrigel." Using this technology, the disk-shaped conventional gel of 0.25% (w/v) collagen fibrils can be concentrated up to 100–133 times and converted into a round collagen vitrigel membrane of 25–33% (w/v) collagen fibrils, which is equivalent to the composition of connective tissue found in the body.²⁷ Relative to conventional collagen gels, this collagen vitrigel membrane offers superior handling, strength, transparency, and permeability to proteins with a molecular weight of 100 kDa or higher.²⁶⁻²⁸ The collagen vitrigel membrane comprises mainly collagen type I and has been reported to be an effective carrier for paracrine assays in three-dimensional *in vitro* culture and *in vivo* drug-delivery systems (DDSs).²⁹

In the present study, we made use of the properties of collagen vitrigel as a DDS. By incorporating TGF- β into the collagen vitrigel, we prepared a carrier for the sustained, slow release of TGF- β without the need for cells. The purpose of this study was to examine the effects of the sustained, slow release of TGF- β on the repair of articular cartilage defects and the tissue-repairing effects of collagen vitrigel alone and as a sustained-release carrier. We implanted the sustained-release carrier into full-thickness articular cartilage defects in Japanese white rabbits, and we confirmed the therapeutic effects. We also conducted *in vitro* research to measure the quantity and duration of the sustained release of TGF- β from impregnated collagen vitrigel.

MATERIALS AND METHODS

We used 36 female Japanese white rabbits, aged ~ 18 weeks and weighing ~ 3 kg. All animal experimentation conformed to the Care and Use of Laboratory Animals (NIH publication No. 85–23, revised 1996) and Tokai University guidelines on animal experimentation (animal experimentation approval number: 151075). In this study, one rabbit with implanted collagen vitrigel suffered a lower-leg fracture during rearing and was euthanized and excluded from the experimental results. No adverse events were observed in any of the other 35 rabbits.

Collagen vitrigel

Various studies of tissue regeneration have made use of the advantages of collagen vitrigel membrane.^{30–36} Collagen xerogel membranes, defined as dried collagen vitrigel membranes without free water, can be prepared by simply revitrifying collagen vitrigel membranes on a separable sheet. Such collagen xerogel membranes are appropriate for longterm preservation because they can be easily converted into collagen vitrigel membranes by rehydration, as reported previously.^{34,36,37} The thin, round membranes of collagen vitrigel with a collagen content of 5.0 mg/cm² and a diameter of 15 mm (Fig. 1) were prepared as reported previously.³⁶ Briefly, 1.8 mL of 0.5% porcine-derived atelocollagen solution was poured into a separable mold with an inner diameter of 15 mm, and the collagen vitrigel membrane was fabricated by gelation, vitrification, and rehydration with phosphate-buffered saline (PBS; Gibco, Grand Island, NY, USA). The membrane was then converted to a collagen xerogel membrane by revitrification on a separable sheet. This collagen xerogel membrane was irradiated with electron

beams and then stored in the dark at 25°C. Immediately before use, the membrane was rehydrated with PBS.

Incorporation of TGF-β1 into the collagen vitrigel

Human TGF- β 1 (R&D Systems, Minneapolis, MN, USA) was dissolved to a final concentration of 10 ng/mL in PBS in a container precoated with 1% bovine serum albumin (BSA; Merck, Darmstadt, Germany) solution. Research on the mechanism of action of TGF- β in cultures of chondrocytes derived from mesenchymal stem cells shows that 10 ng/mL is the optimum concentration of TGF- β during culture.^{19,22,38-42} Therefore, we used this concentration in our experiments. A thin, circular sheet of collagen vitrigel with 5.0 mg/cm² of collagen and a diameter of 15 mm was incubated in this solution for 24 h at 4°C before implantation.

Assessment of the quantity and duration of TGF-β1 released from TGF-β1-incorporated collagen vitrigel

After incubating the collagen vitrigel for 24 h at 4°C in a 10 ng/mL TGF- β 1 solution, the collagen vitrigel was placed in 3 mL of 1% BSA solution and incubated at 37°C. The solution was collected and replaced every 2 days for 14 days (n = 3), and the collected samples were stored at -30° C. A human TGF- β 1 quantikine ELISA Kit (R&D Systems) was used to measure the quantity of TGF- β 1 in the samples.

Implantation

A drill was used to make an osteochondral defect with a diameter of 5 mm and depth of 3 mm in the articular cartilage of the right femoral trochlear groove in 36 Japanese white rabbits (Fig. 2). We irrigated the defect with physiological saline (Nipro, Osaka, Japan) during the drilling to prevent infection and thermal damage. The 36 rabbits were divided into three groups (n = 12 in each group): an untreated group (group A), a collagen vitrigel-implanted group (group B), and a TGF-β1-incorporated collagen vitrigel-implanted group (group C). After covering the defect with collagen vitrigel, we pressed the collagen vitrigel into the femur by reduction of the patella, which we had dislocated to create the defect. We then sutured the quadriceps femoris muscle and tendon to prevent dislocation. Six rabbits from each group were sacrificed at 4 weeks and another six rabbits at 12 weeks after surgery, and their tissues were examined histologically to assess the cartilage repair.

Pain assessment

We used the change in the weight distribution ratio between the affected limb and the unaffected limb as an indicator of pain. This ratio is used widely to assess pain in experimental animals.^{15,43} The weight distribution ratio was measured with an incapacitance tester (Linton Instrumentation, Norfolk, UK). Each rabbit was placed on the tester and allowed to stand on its hind limbs, which were adjusted to rest on two separate sensors. The rabbit was then surrounded by a box to restrict its movement and was allowed to rest in this position for ~5 min, after which the weight distribution was measured. The mean weight distribution ratios were calculated from five measurements taken for

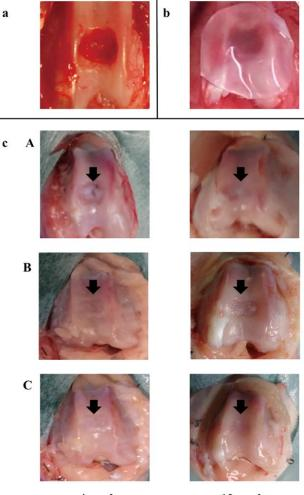

4 weeks

12 weeks

FIGURE 2. Osteochondral defect model and gross appearance of the defects 4 and 12 weeks after surgery. (a) Osteochondral defect model. We created an osteochondral defect (diameter, 5 mm; depth, 3 mm) by drilling into the articular cartilage of the right femoral trochlear groove. (b) Model with transplanted collagen vitrigel. Collagen vitrigel was transplanted to cover the defect in groups B and C. (c) Gross appearance of the defects 4 and 12 weeks after surgery. Filling in of the defect in groups A and B was insufficient at 4 and 12 weeks after surgery. In group C, the defect was filled with cartilaginous tissue at 4 and 12 weeks after surgery.

each rabbit in all groups, and group mean values were calculated from those mean ratios. Measurements were taken at 1, 2, 3, 4, 6, 8, 10, and 12 weeks after surgery. The weight distribution ratio (expressed here as the affected limb weight as a percentage of the total weight) was calculated using the following formula: weight distribution ratio (%) = (affected limb weight/[unaffected limb weight + affected limb weight]) × 100.

Tissue assessment

Animals were sacrificed at 4 and 12 weeks after surgery, and their tissues were examined histologically to confirm the repair of the osteochondral defect at the right femoral trochlear groove of the right knee joint. After sacrifice, the

TABLE I. ICRS	Ш	Histological	Grading	System
---------------	---	--------------	---------	--------

Ti: Tissue morphology (viewed	Basl: Basal integration	Vasc: Vascularization (within the repaired tissue)
under polarized light)		
0%: Full-thickness collagen fibers	0%: No integration	0%: Present
100%: Normal cartilage birefringence	100%: Complete integration	100%: Absent
Matx:	Ftide:	SurfSp:
Matrix staining	Formation of a tidemark	Surface/superficial assessment
(metachromasia)		
0%: No staining	0%: No calcification front	0%: Total loss or complete disruption
100%: Full metachromasia	100%: Tidemark	100%: Resembles intact articular cartilage
Cmorph: Cell morphology	SubBA: Subchondral bone	MDzone: Mid/deep zone assessment
	abnormalities/marrow fibrosis	
0%: No round/oval cells	0%: Abnormal	0%: Fibrous tissue
100%: Mostly round/oval cells	100%: Normal marrow	100%: Normal hyaline cartilage
Colus:	Infl: Inflammation	Hgtot
Chondrocyte clustering (4 or more grouped cells)	innammation	1: Tissue morphology (Ti).
)%: Present	0%: Present	2: Matrix staining (Matx)
100%: Absent	100%: Absent	3: Cell morphology (Cmorph).
SurfA:	AbnCO:	4: Chondrocyte clustering (Cclus).
Surface architecture	Abnormal calcification/	5: Surface architecture (SurfA).
	ossification	6: Basal integration (Basl).
0%: Delamination, or major	0%: Present	7: Formation of a tidemark (Ftide).
irregularity		8: Subchondral bone abnormalities/marrow
100%: Smooth surface	100%: Absent	fibrosis (SubBA).
		9: Inflammation (Infl).
		10: Abnormal calcification/ossification (AbnCO).
		11: Vascularization (Vasc).
		12: Surface/superficial assessment (SurfSp).
		13: Mid/deep zone assessment (MDzone).

This system evaluates repair tissue based on 14 items: 1: Tissue morphology (Ti). 2: Matrix staining (Matx) 3: Cell morphology (Cmorph). 4: Chondrocyte clustering Cclus). 5: Surface architecture (SurfA). 6: Basal integration (Basl). 7: Formation of a tidemark (Ftide). 8: Subchondral bone abnormalities/marrow fibrosis (SubBA). 9: Inflammation (Infl). 10: Abnormal calcification/ossification (AbnCO). 11: Vascularization (Vasc). 12: Surface/superficial assessment (SurfSp). 13: Mid/deep zone assessment (MDzone). The maximum score is 100 points and the minimum score is 0 points for each item. The total score range is from 0 (no repair) to 1300 (normal articular cartilage).

right femur was collected and immobilized in 10% formalin solution, delipidated for 2-3 days with acetone solution, washed with water, and decalcified with 10% ethylenediaminetetraacetic acid for 5-7 days. This process was repeated four times. After trimming, samples were embedded in paraffin. With the defect placed at the center, sections were prepared at 3 µm thickness at right angles and were stained with safranin O and hematoxylin and eosin. And we performed immunohistochemical staining using mouse primary monoclonal antibodies which react with human collagen type II (Daiichi Fine chemical, Toyama, Japan). To immunostain for collagens type II, deparaffinized sections were treated with 0.4% pepsin (DAKO) for 30 min. at 37°C. After washing in distilled water, sections were treated with 0.3% hydrogen peroxide/methanol solution at RT for 15 min. After washing in PBS, sections were blocked with 2.5% normal goat serum (MP-7402, Vector Laboratories, Burlingame, CA, USA) for 10 min. at RT. They were then treated for 3 h at RT with mouse monoclonal antibodies for human type II collagen diluted at 1:100 with 1% BSA in PBS. After washing in PBS, they were treated for 1 h at RT with ImmPRESS

polymer anti-mouse IgG reagent (MP-7402, Vector Laboratories, Burlingame, CA, USA). Finally, they were immersed for 2–8 min. in Tris–HCl buffer (pH 7.6) containing 0.02% diaminobenzidine and 0.005% hydrogen peroxide, and then counterstained with Mayer's hematoxylin.

The International Cartilage Repair Society (ICRS) II histological grading system was used to assign scores. Two blinded board-certified orthopedic surgeons scored the samples, and a mean score was calculated. The ICRS II histological grading system is an assessment method developed by Mainil-Varlet et al.44 This assessment method assigns scores for 13 items: 1: Tissue morphology (Ti). 2: Matrix staining (Matx), 3: Cell morphology (Cmorph), 4: Chondrocyte clustering (Cclus), 5: Surface architecture (SurfA), 6: Basal integration (Basl), 7: Formation of a tidemark (Ftide), 8: Subchondral bone abnormalities/marrow fibrosis (SubBA), 9: Inflammation (Infl), 10: Abnormal calcification/ossification (AbnCO), 11: Vascularization (Vasc), 12: Surface/superficial assessment (SurfSp), 13: Mid/deep zone assessment (MDzone). The maximum score is 100 points and the minimum score is 0 points for each item

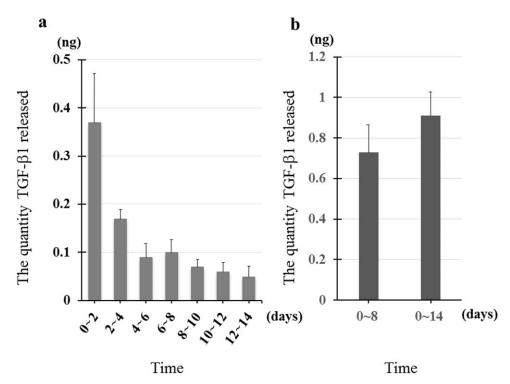

FIGURE 3. Quantity of released TGF- β 1 measured every 2 days and total quantity released. (a) Quantity of TGF- β 1 released measured every 2 days up to 14 days after surgery. (b) Total quantity of released TGF- β 1 measured up to 8 and 14 days after surgery.

(Table I). We did not do a single score overall assessment in this study.

Statistical analysis

All data except the weight distribution ratio are expressed as mean \pm standard deviation. The weight distribution ratio is expressed as mean \pm standard error (SE). Analysis of variance was used to analyze all data. The Holm–Bonferroni method was used for *post hoc* testing. Statistical significance was set at p < 0.05.

RESULTS

Quantity of TGF-β1 released *in vitro* from TGF-β1incorporated collagen vitrigel over 2 weeks

The duration and quantity of TGF- β 1 released from the TGF- β 1-incorporated collagen vitrigel were measured. The quantity of TGF- β 1 released at different times after incorporation was 0.37 ± 0.10 ng at 0–2 days, 0.17 ± 0.02 ng at 2–4 days, 0.09 ± 0.02 ng at 4–6 days, 0.10 ± 0.01 ng at 6–8 days, 0.07 ± 0.01 ng at 8–10 days, 0.06 ± 0.01 ng at 10–12 days, and 0.05 ± 0.01 ng at 12–14 days. We next measured the sustained release of TGF- β 1 for 2 weeks (Fig. 3). The total quantity of TGF- β released was 0.73 ± 0.13 ng over the first 8 days and 0.91 ± 0.12 ng over the entire 14 days after incorporation (Fig. 3).

Pain assessment as measured by the weight distribution ratio between the affected and unaffected limbs

The weight distribution ratio was compared from 1 to 12 weeks after surgery (Fig. 4). From 1 to 12 weeks, the ratio

improved from $35.6\% \pm 2.1\%$ to $43.6\% \pm 1.2\%$ in Group A, from $37.0\% \pm 1.4\%$ to $43.6 \pm 1.4\%$ in group B, and from $38.8\% \pm 2.1\%$ to $44.5\% \pm 1.5\%$ in group C. At 1 week after surgery, the difference between groups A and C was significant. At 2 weeks after surgery, the ratio was $36.7\% \pm 0.7\%$ in group A, $39.0\% \pm 0.9\%$ in group B, and $45.5\% \pm 0.3\%$ in group C; the differences between groups A, B, and C were significant. At 3 weeks after surgery, the ratio was $41.4\% \pm$ 1.5% in group A, $43.7\% \pm 0.4\%$ in group B, and $45.4\% \pm$ 0.4% in group C; the differences between groups A, B, and

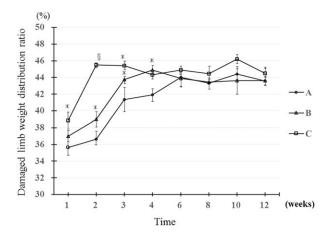

FIGURE 4. Damaged limb weight distribution ratio (%) after surgery. p < 0.05 was considered significant. (*) versus group A, (§) versus group B. Damaged limb weight distribution ratio (%) = damaged limb load (g)/[undamaged limb load (g) + damaged limb load (g)] \times 100. The damaged limb weight distribution ratios (mean ± SE) in weeks 1, 2, 3, 4, 6, 8, 10, and 12 after surgery are shown.

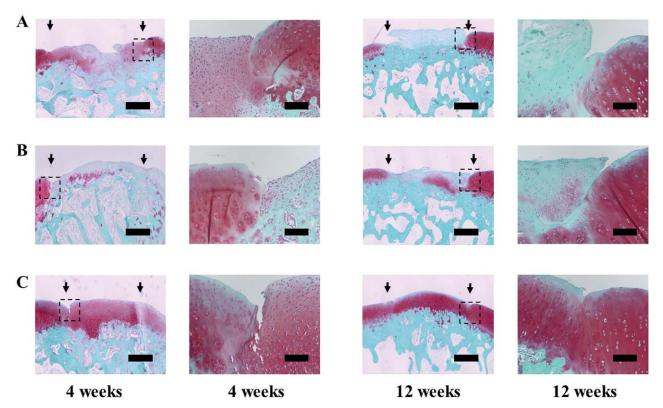

FIGURE 5. Histological observations of repair tissue. Samples were stained with Safranin O at 4 and 12 weeks after surgery (bar = 100 μ m). Higher magnification images for each sample are shown to the right of each image (bar = 100 μ m). The higher-magnification images represent the tissue enclosed by black squares in the lower magnification images. Group A: untreated group. Group B: collagen vitrigel-implanted group. Group C: TGF- β 1-incorporated collagen vitrigel-implanted group.

C were significant. At 4 weeks after surgery, the ratio was $41.9\% \pm 0.8\%$ in group A, $44.9\% \pm 0.1\%$ in group B, and $44.3\% \pm 0.5\%$ in group C; the differences were significant between groups A and B, and between groups A and C. However, no significant differences were observed between the groups at 6, 8, 10, and 12 weeks after surgery.

The time needed for significant recovery differed between groups: group A took 6 weeks, group B took 4 weeks, and group C took 2 weeks. Group A showed significant improvement of the weight distribution ratio between 1 and 6 weeks after surgery, and group B showed significant improvement between 1 and 4 weeks after surgery but no further significant improvement both groups. Group C showed significant improvement between 1 and 2 weeks after surgery but no further significant improvement. At 2 and 3 weeks after surgery, the differences of the weight distribution ratio between groups B and C were significant. At 2, 3, and 4 weeks after surgery, the differences between group A and the other groups were significant.

Tissue assessment (characteristic of the tissue of each group and ICRS II scores)

We divided the 36 Japanese white rabbits into three groups (n = 12) and sacrificed six animals from each group at 4 and 12 weeks after surgery. One rabbit in group B, which was to be sacrificed at 12 weeks after surgery, experienced a lower-leg fracture and was

euthanized. No other adverse events, such as infections, were observed during the experiment. After sacrifice, the right femur was collected and the osteochondral defects were assessed using the ICRS II histological grading system (Table I, Fig. 5). We used collagen type II staining as an indicator of the restoration of cartilage tissue, and hematoxylin and eosin staining as an indicator of inflammation. We visually confirmed that collagen vitrigel was absorbed by 4 weeks after surgery.

The histology of regenerated cartilage representing the average score for group A 4 weeks after surgery indicates defect filling with fibrous tissue and poor defect filling rates. At best, the histology indicates defect filling with hyaline cartilage-like repair tissue. At worst, the defect was not repaired at all. The histology of regenerated cartilage representing the average score for group A 12 weeks after surgery indicates defect filling with fibrous tissue and cartilage-like repair tissue. At best, the histology indicates defect filling with fibrous tissue and cartilage-like repair tissue. At best, the histology indicates defect filling with hyaline cartilage-like repair tissue. At worst, the defect was not repaired at all.

The histology of regenerated cartilage representing the average score for group B 4 weeks after surgery indicates defect filling with fibrous tissue and fibrocartilage-like repair tissue. At best, the histology indicates defect filling with hyaline cartilage-like repair tissue. At worst, the defect was not repaired at all. The histology the average and best score for group A 12 weeks after surgery indicates histology

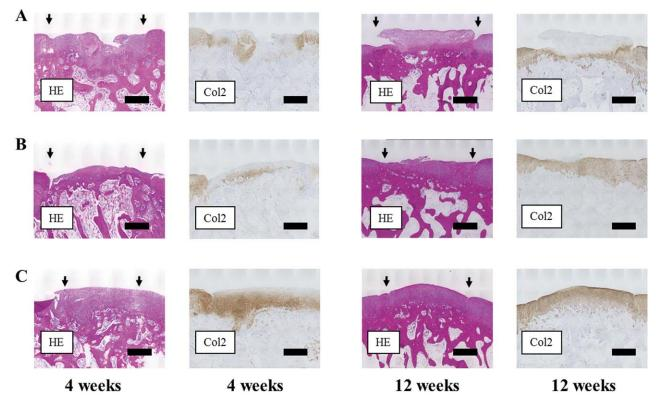

FIGURE 6. Histological observations of repair tissue. Samples were stained with hematoxylin and eosin and antibody to collagen type II at 4 and 12 weeks after surgery (bar = 1000 μ m). Group A: untreated group. Group B: collagen vitrigel-implanted group. Group C: TGF- β 1-incorporated collagen vitrigel-implanted group.

almost similar to group B 4 weeks after surgery. At worst, the histology indicates defect filling with fibrous tissue and fibrocartilage-like repair tissue but defect-filling rate was about 60%.

The histology of regenerated cartilage representing the average score for group C 4 weeks after surgery indicates defect filling with tissue staining for safranin O and collagen II. At best, the histology indicates repair with cartilage like properties. At worst, the histology indicates defect filling with cartilage tissue but with poor lateral integration and a lack of formation of a tidemark. The average, best, and worst scores of group A 12 weeks after surgery indicates histology almost similar to group C 4 weeks after surgery.

We evaluated collagen type II staining (Fig. 6). We observed pale weak staining in groups A and B at 4 and 12 weeks but did not observe staining in most of the repair tissue. We observed staining in most of the repair tissue in group C at 4 and 12 weeks. The defect in group C appeared to contain more collagen type II compared with that in with groups A and B. We used hematoxylin and eosin staining to identify inflammation (Fig. 6). At 4 weeks, only a few sections of tissue from groups A and B showed mild invasion and accumulation of lymphocytes, which confirmed that there was no inflammatory reaction in almost all of the repair tissue.

In the groups sacrificed at 4 weeks after surgery, the ICRS II scores were 701.2 ± 116.5 in group A, 744.2 ± 97.6

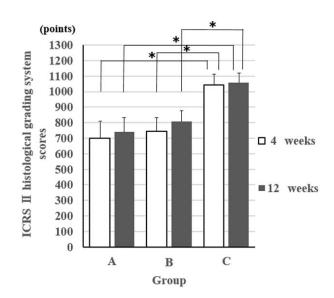

FIGURE 7. ICRS II histological grading system scores. p < 0.05 was considered significant. The total score ranges from 0 (no repair) to 1300 (normal articular cartilage). Group A received an osteochondral defect only, group B received the defect and collagen vitrigel transplantation, and group C received the defect and TGF- β 1-incorporated collagen vitrigel transplantation. The animals were sacrificed and the tissues were examined 4 and 12 weeks after surgery. (note: one rabbit in group B was injured and euthanized during the experiment, and was excluded from the data analysis.)

TABLE II. ICRS II Histological Grading System Results at 4 Weeks (Values are the Mean \pm SE)

	А	В	С
Ti	53.7 ± 11.0	$\textbf{49.8} \pm \textbf{14.5}$	$\textbf{82.0} \pm \textbf{5.8}$
Matx	$\textbf{42.2} \pm \textbf{13.7}$	$\textbf{45.9} \pm \textbf{18.2}$	$\textbf{75.2} \pm \textbf{12.7}$
Cmorph	44.2 ± 13.6	$\textbf{48.1} \pm \textbf{16.3}$	$\textbf{76.3} \pm \textbf{9.1}$
Cclus	$\textbf{28.4} \pm \textbf{13.5}$	$\textbf{25.3} \pm \textbf{9.6}$	64.6 ± 12.6
SurfA	68.7 ± 10.4	53.0 ± 13.5	88.3 ± 3.9
Basl	$\textbf{40.8} \pm \textbf{7.9}$	53.6 ± 12.5	$\textbf{73.1} \pm \textbf{8.6}$
Ftide	$\textbf{25.6} \pm \textbf{8.8}$	$\textbf{37.0} \pm \textbf{9.7}$	69.4 ± 9.8
SubBA	$\textbf{43.9} \pm \textbf{10.7}$	$\textbf{52.1} \pm \textbf{15.4}$	$\textbf{80.1} \pm \textbf{4.7}$
Infl	$\textbf{100.0} \pm \textbf{0.0}$	100.0 ± 0.0	100.0 ± 0.0
AbnCO	$\textbf{65.9} \pm \textbf{12.0}$	$\textbf{79.8} \pm \textbf{6.8}$	85.7 ± 6.31
Vasc	$\textbf{100.0} \pm \textbf{0.0}$	100.0 ± 0.0	100.0 ± 0.0
SurfSp	$\textbf{38.7} \pm \textbf{11.9}$	$\textbf{42.3} \pm \textbf{13.0}$	$\textbf{75.2} \pm \textbf{6.9}$
MDzone	$\textbf{49.2} \pm \textbf{14.3}$	$\textbf{57.3} \pm \textbf{14.6}$	$\textbf{73.9} \pm \textbf{12.4}$
Total	$\textbf{701.2} \pm \textbf{116.5}$	$\textbf{744.2} \pm \textbf{97.6}$	1043.8 ± 60.4

The maximum score is 100 points and the minimum score is 0 points for each item. The total score range is from 0 (no repair) to 1300 (normal articular cartilage). The results were as follows group (A): 701.2 ± 116.5 ; group (B): 744.2 ± 97.6 ; group (C): 1043.8 ± 60.4 . Group (C) exhibited higher Ti, Matx, Cclus, SurfA, Basl, Ftide, SubBA, SurfSp, and MDzone than groups (A) and (B). Groups (A) and (B) did not have major differences.

in group B, and 1043 ± 60.4 in group C (Fig. 7). The differences were significant between groups A and C, and between groups B and C. For the individual ICRS II items assessed, Matx, Cmorph, and Ftide differed significantly between groups C and A, and between groups B and C. The values for all ICRS II items excluding Infl and Vasc were higher in group C than in groups A and B. For the individual ICRS II items assessed, groups A and B did not have major differences (Table II).

In the groups sacrificed at 12 weeks after surgery, the ICRS II score was 740.9 ± 79.8 in group A, 809.9 ± 68.9 in group B, and 1059.5 ± 58.2 in group C (Fig. 7). The difference was significant between groups A and C, and between groups B and C. For the individual ICRS II items assessed, Ti, Matx, Cmorph, and Ftide differed significantly between groups C and A, and between groups C and B. The values for all ICRS II items excluding Infl and Vasc were higher in group C than in groups A and B. For the individual ICRS II items assessed, groups A and B did not have major differences (Table III). In group A, no significant differences were observed for total ICRS II scores between 4 and 12 weeks after surgery. Similarly, no significant differences were observed between 4 and 12 weeks for either groups B or C.

DISCUSSION

Several *in vitro* studies of carriers for the sustained release of TGF- β have been reported.⁴⁵⁻⁴⁷ This study is the first to perform *in vitro* experiments to assess collagen vitrigel as a sustained-release carrier for TGF- β 1. Measurement of the duration and quantity of TGF- β 1 released showed a sustained release of 0.37 ng over the first 2 days after impregnation, which accounted for 40% of the total quantity released over the 14 days of measurement. Thereafter, the quantity released decreased gradually. During the second week following incorporation, sustained release of ~0.2 ng was observed, which confirmed the sustained, slow release of TGF- β 1. Nicoll et al.⁴⁵ reported a sustained release of ~0.5% TGF- β 1 injected into a gel during the first week. We measured the sustained release of ~3% of the injected TGF- β 1 during the first week after incorporation. This confirmed the sustained release of TGF- β from the collagen vitrigel.

Research on the mechanism of action of TGF-B in cultures of chondrocytes derived from mesenchymal stem cells has shown that 10 ng/mL is the optimum concentration of TGF-B during culture and that 1 week is the optimum duration of action after administration.^{19,22,38-42} Continued sustained release of a large quantity of TGF- β inside a joint should be prevented because this can increase the formation of cartilaginous tissue.^{48,49} Thus, it is believed that both the environment and carrier must allow for early sustained release of an appropriate quantity of TGF- β to allow it to act effectively on the cartilage defect. In this regard, because of the confirmed sustained-release duration of 2 weeks, we feel that the collagen vitrigel satisfies this requirement. Analysis of the affected parts of rabbits sacrificed at 4 weeks after surgery also showed that no collagen vitrigel remained; therefore, the collagen vitrigel is believed to have been absorbed within 4 weeks.

The weight distribution ratio between the affected and unaffected limbs was measured as an indication of postoperative pain. This ratio improved at 12 weeks after surgery and did not differ significantly between groups. However, group A required 6 weeks to reach maximum improvement, whereas groups B and C showed near-maximum improvement at 4 and 2 weeks after surgery, respectively. Ito et al.¹⁵ used a similar method to assess the weight

TABLE III. ICRS Histological Grading System Results at 12 Weeks (Values are the Mean \pm SE)

	А	В	С
Ti	52.6 ± 10.6	$\textbf{63.6} \pm \textbf{9.6}$	91.4 ± 2.4
Matx	$\textbf{35.2} \pm \textbf{11.9}$	$\textbf{39.9} \pm \textbf{10.3}$	85.0 ± 7.5
Cmorph	$\textbf{38.9} \pm \textbf{13.6}$	$\textbf{37.1} \pm \textbf{9.6}$	$\textbf{79.6} \pm \textbf{7.9}$
Cclus	$\textbf{24.3} \pm \textbf{10.5}$	$\textbf{24.5} \pm \textbf{6.0}$	$\textbf{70.7} \pm \textbf{12.9}$
SurfA	67.1 ± 6.1	$\textbf{63.8} \pm \textbf{13.8}$	$\textbf{82.3} \pm \textbf{4.3}$
Basl	58.8 ± 12.3	$\textbf{72.8} \pm \textbf{7.0}$	$\textbf{73.2} \pm \textbf{5.9}$
Ftide	$\textbf{30.3} \pm \textbf{8.2}$	$\textbf{47.6} \pm \textbf{8.0}$	$\textbf{71.0} \pm \textbf{7.4}$
SubBA	$\textbf{65.1} \pm \textbf{12.3}$	$\textbf{70.1} \pm \textbf{7.9}$	$\textbf{70.0} \pm \textbf{6.8}$
Infl	$\textbf{100.0} \pm \textbf{0.0}$	$\textbf{100.0} \pm \textbf{0.0}$	100.0 ± 0.0
AbnCO	69.8 ± 11.0	$\textbf{78.3} \pm \textbf{6.14}$	$\textbf{80.8} \pm \textbf{6.3}$
Vasc	100.0 ± 0.0	$\textbf{100.0} \pm \textbf{0.0}$	100.0 ± 0.0
SurfSp	54.4 ± 8.8	$\textbf{55.6} \pm \textbf{11.8}$	$\textbf{75.1} \pm \textbf{6.5}$
MDzone	44.3 ± 11.7	$\textbf{56.7} \pm \textbf{9.9}$	$\textbf{80.6} \pm \textbf{7.9}$
Total	$\textbf{740.9} \pm \textbf{79.8}$	$\textbf{809.9} \pm \textbf{68.9}$	1059.5 ± 58.2

The maximum score is 100 points and the minimum score is 0 points for each item. The total score range is from 0 (no repair) to 1300 (normal articular cartilage). The results were as follows group (A): 740.9 \pm 79.8; group (B): 809.9 \pm 68.9; group (C): 1059.5 \pm 58.2. Group (C) exhibited higher Ti, Matx, Cclus, Ftide, SurfSp, and MDzone than groups (A) and (B). Groups (A) and (B) did not have major differences.

distribution ratio in their research on the repair of articular cartilage defects using cell sheets and reported changes up to 4 weeks. Ito et al.¹⁵ reported that the weight distribution ratio improved from $35.6\%\pm1.1\%$ to $49.6\%\pm0.1\%$ in the first 4 weeks in articular cartilage treated with cartilage cell sheets. Group C in our study exhibited improvement by 3 weeks after surgery similar to that in the animals in the study by Ito et al.¹⁵ However, we found no improvement in the weight distribution ratio after this point. We believe that the cell sheets provide sustained release of various cytokines in addition to TGF-B1 and that these also contribute to articular cartilage repair.¹⁷ Regardless of whether other cytokines are involved, the sustained release of TGF-B1 alone seems to be related to the similar improvements in early pain assessment in group C in this study and the cell sheet-treated group in the study by Ito et al.

The histological assessment showed that group C exhibited significant improvement relative to groups A and B at 4 and 12 weeks after surgery. No significant differences were observed between 4 and 12 weeks within each group. These results suggest that the early, sustained, slow release of TGF-B1 into the cartilage defect contributed to improved tissue repair starting immediately after surgery. For the items of the ICRS II score, improvements were observed in many items, and these improvements are considered to be a characteristic effect of TGF-B1. We confirmed that subchondral bone intruded into the repair cartilage area with some samples of the group for 12 weeks. We believe that subchondral bone intruded into the space that was not filled because of slow or poor repair. In a study in which liposomal TGF-B1 was injected to treat articular cartilage defects, Abe et al.²⁰ found that the extent of improvement did not differ between the group injected with TGF- β 1 alone and the control group but that the tissue was repaired with fibrous cartilage tissue. In our study, we observed that the repair tissue contained hyaline cartilage, which suggests that the sustained, slow release of TGF-B1 stimulated regeneration by a better quality of cartilage. By contrast, in a study using a hydrogel scaffold and TGF-B used to treat articular cartilage defects, Holland et al.46 reported that the sustained, slow release of TGF- β alone failed to produce a more favorable improvement in tissue compared with an untreated group. The possible reasons for the different findings include differences in the environment between in vivo and in vitro experimentation or differences in the defect position and size. Collagen vitrigel is a carrier with good tissue-engraftment capacity and whose implantation has been reported to induce tissue repair.32,33,35,36 This implies that, compared with other carriers, the sustained, slow release of TGF- β into articular cartilage produces more effective results.

The ICRS II score did not show significant differences between groups A and B for the items. And there were no significant differences in the total score between these groups, which suggests that there was no effective cartilage repair in the vitrigel-only-treated group (group B).

The present study suggests that sustained, slow release of TGF-B1 over 2 weeks contributes to early improvement in pain and tissue repair of articular cartilage. The results also confirm that collagen vitrigel is useful as a sustainedrelease carrier. However, although we identified areas where collagen vitrigel improved the quality of the repaired cartilage tissue, treatment with collagen vitrigel alone did not produce the same effects as those of the TGF-Bincorporated collagen vitrigel. Our study confirmed that sustained, slow release of TGF-B1 occurred for 2 weeks and that 40% of the total quantity was released in the first 2 days; however, the mean sustained release could not be confirmed. The quantity of TGF-B1 released (0.91 ng) was also less than the intended 10 ng. Further improvement to the carrier to achieve the sustained release of a greater quantity of TGF-B1 into articular cartilage defects is a future challenge.

Further evaluation of the repair tissue is needed before this technology can be applied to humans. Collagen vitrigel offers the advantages of easy manufacturing and handling of various sizes. In this study, we confirmed that collagen vitrigel was effective as a controlled-release carrier in a rabbit osteochondral defect model. We plan to evaluate further the duration of the controlled-release effect and optimum quantity of TGF- β incorporated into the gel using both *in vitro* and larger animal studies.

CONCLUSION

Collagen vitrigel is an effective carrier for the sustained release of TGF- β 1. Implantation of TGF- β 1-incorporated collagen vitrigel increased the early mitigation of pain and articular cartilage repair.

ACKNOWLEDGMENTS

We are grateful to the Education and Research Support Center, Tokai University.

REFERENCES

- Brittberg M, Lindahl A, Nilsson A, Ohlsson C, Isaksson O, Peterson L. Treatment of deep cartilage defects in the knee with autologous chondrocyte transplantation. N Engl J Med 1994;331: 889–895.
- Peterson L, Minas T, Brittberg M, Nilsson A, Sjögren-Jansson E, Lindahl A. Two- to 9-year outcome after autologous chondrocytes transplantation of the knee. Clin Orthop Relat Res 2000;374:212– 234.
- Nakahara N, Miyama T, Engebretsen L, Yoshikawa H, Shino K. Cell-based therapy in articular cartilage lesions of the knee. Arthroscopy 2009;25:531–552.
- Pei M, He F, Boyce BM, Kish VL. Repair of full knee thickness femoral condyle cartilage defects using allogenic synovial cellengineered tissue constructs. Osteoarthritis Cartilage 2009;17:714– 722.
- Matsue Y, Yamamuro T, Hama H. Arthroscopic multiple osteochondral transplantation to the chondral defect in the knee associated with anterior cruciate ligament disruption. Arthroscopy 1993; 9:318–321.
- Newman AP. Articular cartilage repair. Am J Sports Med 1998;26: 309–324.
- Steadman JR, Briggs KK, Rodrigo JJ, Kocher MS, Gill TJ, Rodkey WG. Outcome of microfracture for traumatic chondral defects of the knee: average 11-year follow-up. Arthroscopy 2003;19:477– 484.

- Okano T, Yamada N, Sakai H, Sakurai Y. A novel recovery system for cultured cells using plasma-treated polystyrene cells dishes grafted with poly(*N*-isopropylacrylamide). J Biomed Mater Res 1993;27:1243–1251.
- Okano T, Yamada N, Okuhara M, Sakai H, Sakurai Y. Mechanism of cell detachment from temperature-modulated, hydrophilic-hydrophobic polymer surfaces. Biomaterials 1995;16:297– 303.
- Kaneshiro N, Sato M, Ishihara M, Mitani G, Sakai H, Mochida J. Bioengineered chondrocyte sheets may be potentially useful for the treatment of partial thickness defects of articular cartilage. Biochem Biophys Res Commun 2006;349:723–731.
- Kaneshiro N, Sato M, Ishihara M, Mitani G, Sakai H, Kikuchi T, Mochida J. Cultured articular chondrocytes sheets for partial thickness cartilage defects utilizing temperature-responsive culture dishes. Eur Cell Mater 2007;13:87–92.
- Mitani G, Sato M, Lee JI, Kaneshiro N, Ishihara M, Ota N, Kokubo M, Sakai H, Kikuchi T, Mochida J. The properties of bioengineered chondrocyte sheets for cartilage regeneration. BMC Biotechnol 2009;9:17.
- Sato M. Cell sheet technologies for cartilage repair. In: Archer C, Ralphs J, editors. Regenerative medicine and biomaterials for the repair of connective tissues. Sawston, UK: Woodhead Publishing; 2010. pp 251–265.
- Ebihara G, Sato M, Yamato M, Mitani G, Kutsuna T, Nagai T, Ito S, Ukai T, Kobayashi M, Kokubo M, Okano T, Mochida J. Cartilage repair in transplanted scaffold-free chondrocyte sheets using a minipig model. Biomaterials 2012;33:2846–2851.
- Ito S, Sato M, Yamato M, Mitani G, Kutsuna T, Nagai T, Ukai T, Kobayashi M, Kokubo M, Okano T, Mochida J. Repair of articular cartilage defect with layered chondrocyte sheets and cultured synovial cells. Biomaterials 2012;33:5278–5286.
- Kokubo M, Sato M, Yamato M, Mitani G, Kutsuna T, Ebihara G, Okano T, Mochida J. Characterization of chondrocyte sheets prepared using a co-culture method with temperatureresponsive culture inserts. J Tissue Eng Regen Med 2016;10:486– 495.
- Hamahashi K, Sato M, Yamato M, Kokubo M, Mitani G, Ito S, Nagai T, Ebihara G, Kutsuna T, Okano T, Mochida J. Studies of the humoral factors produced by layered chondrocyte sheets. J Tissue Eng Regen Med 2015;9:24–30.
- Blaney Davidson EN, Vitters EL, van der Kraan PM, van den Berg WB. Expression of transforming growth factor-β (TGF-β) and the TGF-β signalling molecule SMAD-2P in spontaneous and instability-induced osteoarthritis: role in cartilage degradation, chondrogenesis and osteophyte formation. Ann Rheum Dis 2006; 65:1414–1421.
- Madry H, Rey-Rico A, Venkatesan JK, Johnstone B, Cucchiarini M. Transforming growth factor beta-releasing scaffolds for cartilage tissue engineering. Tissue Eng B Rev 2014;20:106–125.
- Abe T, Yamada H, Nakajima H, Kikuchi T, Takaishi H, Tadakuma T, Fujikawa K, Toyama Y. Repair of full-thickness cartilage defects using liposomal transforming growth factor-β1. J Orthop Sci 2003;8:92–101.
- Khoshfetrat AB, Kino-Oka M, Takezawa Y, Sato Y, Yamamoto T, Sugawara K, Taya M. Effect of transforming growth factor-β1 on morphological characteristics relating to migration and differentiation of rabbit chondrocytes cultured in collagen gels. J Biosci Bioeng 2008;106:547–553.
- Kopesky PW, Vanderploeg EJ, Kisiday JD, Frisbie DD, Sandy JD, Grodzinsky AJ. Controlled delivery of transforming growth factor β1 by self-assembling peptide hydrogels induces chondrogenesis of bone marrow stromal cells and modulates Smad2/3 signaling. Tissue Eng A 2010;17:83–92.
- Dinbergs ID, Brown L, Edelman ER. Cellular response to transforming growth factor-β1 and basic fibroblast growth factor depends on release kinetics and extracellular matrix interactions. J Biol Chem 1996;271:29822–29829.
- 24. Nimni ME. Polypeptide growth factors: targeted delivery systems. Biomaterials 1997;18:1201–1225.
- 25. Takushi E, Asato L, Nakada T. Edible eyeballs from fish. Nature 1990;345:298–299.

- Takezawa T, Ozaki K, Nitani A, Takabayashi C, Shimo-Oka T. Collagen vitrigel: A novel scaffold that can facilitate a threedimensional culture for reconstructing organoids. Cell Transplant 2004;13:463–473.
- Takezawa T, Fukuda M, McIntosh-Ambrose W, Ko JA, Elisseeff J, Haga S, Ozaki M, Kato K, Wang PC, Uchino T, Nishida T. Development of novel cell culture systems utilizing the advantages of collagen vitrigel membrane. Yakugaku Zasshi 2010;130: 565–574.
- Takezawa T, Nitani A, Shimo-Oka T, Takayama Y. A proteinpermeable scaffold of a collagen vitrigel membrane useful for reconstructing crosstalk models between two different cell types. Cells Tissues Org 2007;185:237–241.
- Takezawa T, Takeuchi T, Nitani A, Takayama Y, Kino-Oka M, Taya M, Enosawa S. Collagen vitrigel membrane useful for paracrine assays *in vitro* and drug delivery system *in vivo*. J Biotechnol 2007;131:76–83.
- Takezawa T, Ozaki K, Takabayashi C. Reconstruction of a hard connective tissue utilizing a pressed silk sheet and type-I collagen as the scaffold for fibroblasts. Tissue Eng 2007;13:1357– 1366.
- Haga S, Takezawa T, Ozawa T, Remington SJ, Morita N, Ozaki M. 'Collagen vitrigel sheet' as a novel drug delivery bio-material. IFMBE Proc 2012;37:1354–1357.
- Tada Y, Takezawa T, Tani A, Nakamura T, Omori K. Collagen vitrigel scaffold for regenerative medicine of the trachea: Experimental study and quantitative evaluation. Acta Otolaryngol 2012;132: 447–452.
- Tani A, Tada Y, Takezawa T, Wada I, Imaizumi M, Nomoto Y, Nomoto M, Omori K. Regenerative process of tracheal epithelium using a collagen vitrigel sponge scaffold. Laryngoscope 2013;123: 1469–1473.
- Yamaguchi H, Kojima H, Takezawa T. Vitrigel-eye irritancy test method using HCE-T cells. Toxicol Sci 2013;135:347–355.
- Yoshida J, Oshikata-Miyazaki A, Yokoo S, Yamagami S, Takezawa T, Amano S. Development and evaluation of porcine atelocollagen vitrigel membrane with a spherical curve and transplantable artificial corneal endothelial grafts. Invest Ophthalmol Vis Sci 2014;55:4975–4981.
- Aoki S, Takezawa T, Ikeda S, Narisawa Y, Oshikata-Miyazaki A, Miyauchi S, Hirayama H, Sawaguchi T, Chimuro T, Toda S. A new cell-free bandage-type artificial skin for cutaneous wounds. Wound Repair Regen 2015;23:819–829.
- 37. Takezawa T, Aoki S, Oshikata A, Okamoto C, Yamaguchi H, Narisawa Y, Toda S. A novel material of high density collagen fibrils: a collagen xerogel membrane and its application to transplantation in vivo and a culture chamber in vitro. Presented at the 24th European Conference on Biomaterials (September 4–8, 2011), Medimond, Bologna; 2012. pp 181–185.
- Mehlhorn AT, Schmal H, Kaiser S, Lepski G, Finkenzeller G, Stark GB, Südkamp NP. Mesenchymal stem cells maintain TGF-βmediated chondrogenic phenotype in alginate bead culture. Tissue Eng 2006;12:1393–1403.
- 39. Moioli EK, Mao JJ. Chondrogenesis of mesenchymal stem cells by controlled delivery of transforming growth factor- β 3. Conf Proc IEEE Eng Med Biol Soc 2006;1:2647–2650.
- 40. Fan H, Zhang C, Li J, Bi L, Qin L, Wu H, Hu Y. Gelatin microspheres containing TGF-β3 enhance the chondrogenesis of mesenchymal stem cells in modified pellet culture. Biomacromolecules 2008;9:927–934.
- 41. Bian L, Zhai DY, Tous E, Rai R, Mauck RL, Burdick JA. Enhanced MSC chondrogenesis following delivery of TGF-β3 from alginate microspheres within hyaluronic acid hydrogels *in vitro* and *in vivo*. Biomaterials 2011;32:6425–6434.
- Shintani N, Hunziker EB. Differential effects of dexamethasone on the chondrogenesis of mesenchymal stromal cells: Influence of microenvironment, tissue origin and growth factor. Eur Cell Mater 2011;22:302–320.
- Mihara M, Higo S, Uchiyama Y, Tanabe K, Saito K. Different effects of high molecular weight sodium hyaluronate and NSAID on the progression of the cartilage degeneration in rabbit OA model. Osteoarthritis Cartilage 2007;15:543–549.

- 44. Mainil-Varlet P, Damme BV, Nesic D, Knutsen G, Kandel R, Roberts S. A new histology scoring system for the assessment of the quality of human cartilage repair: ICRS II. Am J Sports Med 2010;38:880.
- Nicoll SB, Radin S, Santos EM, Tuan RS, Ducheyne P. *In vitro* release kinetics of biologically active transforming growth factorβ3 from a novel porous glass carrier. Biomaterials 1997;18:853– 859.
- Holland TA, Bodde EW, Cuijpers VM, Baggett LS, Tabata Y, Mikos AG, Jansen JA. Degradable hydrogel scaffolds for *in vivo* delivery of single and dual growth factor in cartilage repair. Osteoarthritis Cartilage 2007;15:187–197.
- Sohier J, Hamann D, Koenders M, Cucchiarini M, Madry H, van Blitterswijk C, de Groot K, Bezemer JM. Tailored release of TGFβ1 from porous scaffolds for cartilage tissue engineering. Int J Pharm 2007;332:80–89.
- van Beuningen HM, Glansbeek HL, van der Kraan PM, van den Berg WB. Osteoarthritis-like changes in the murine knee joint resulting from intra-articular transforming growth factor-β injection. Osteoarthritis Cartilage 2000;8:25–33.
- 49. Bakker AC, van de Loo FA, van Beuningen HM, Sime P, van Lent PL, van der Kraan PM, Richards CD, van den Berg WB. Overexpression of active TGF-beta-1 in the murine knee joint: Evidence for synovial-layer-dependent chondro-osteophyte formation. Osteoarthritis Cartilage 2001;9:128–136.